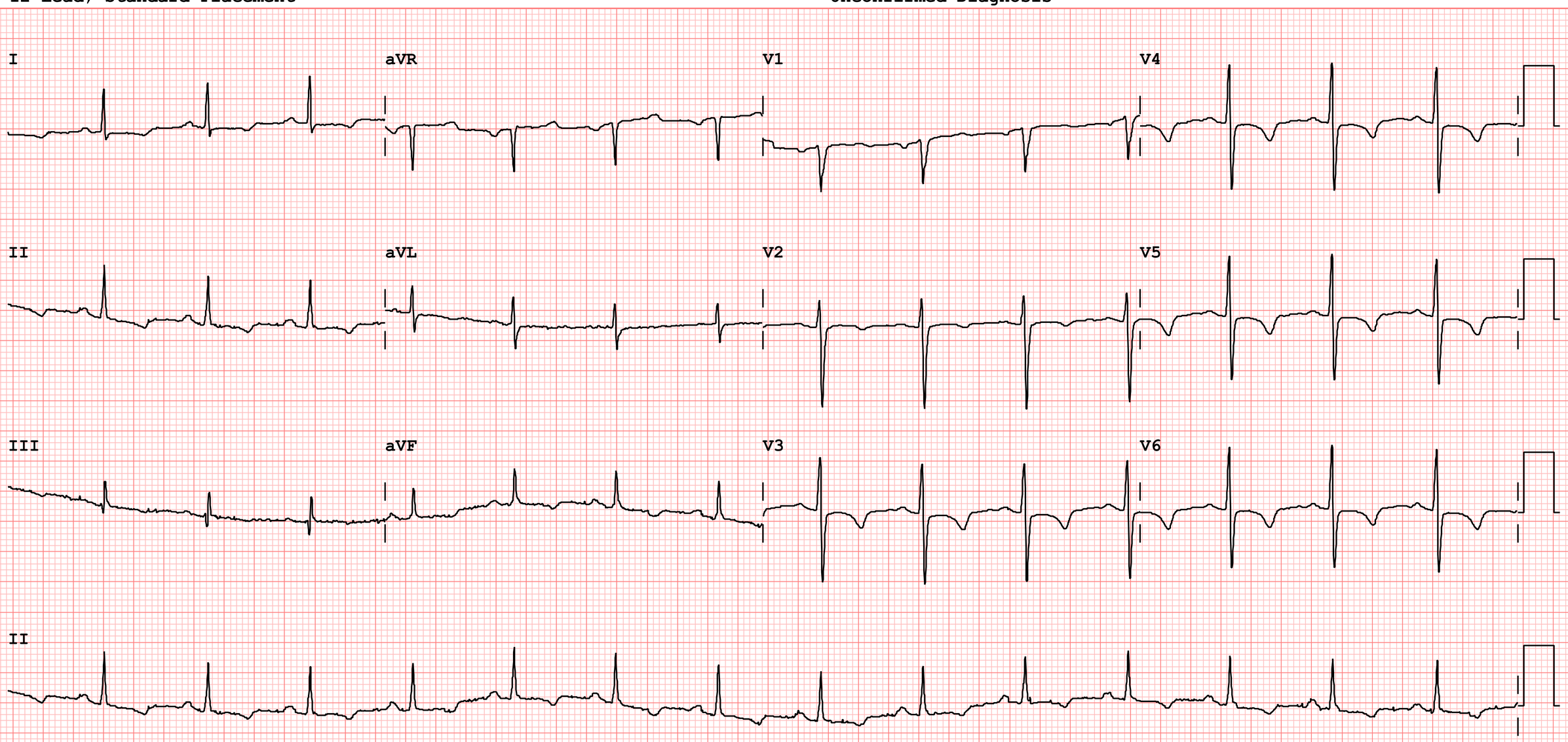
EERAGANI RAMKUMAR 28/03/2024 10:58:35

40 Years Male SRINIVASA HEART CENTRE,HNK,WGL.

Rate	88	. SINUS RHYTHM.....normal P axis, V-rate 50- 99
RR	682	. ABNORMAL R-WAVE PROGRESSION, LATE TRANSITION.....QRS area<0 in V5/V6
PR	152	. ABNORMAL T, CONSIDER ISCHEMIA, DIFFUSE LEADS.....T <-0.20mV, ant/lat/inf
QRSD	78	. BASELINE WANDER IN LEAD(S) V2
QT	361	
QTcB	437	
QTcF	410	
--AXIS--		
P	45	
QRS	48	
T	225	

- ABNORMAL ECG -

12 Lead; Standard Placement Unconfirmed Diagnosis



Device: Speed: 25 mm/sec Limb: 10 mm/mV Chest: 10.0 mm/mV F 60~ 0.15-150 Hz 100B CL P?